

A New Approach to Classification of Pilonidal Disease

Pilonidal Sinüs Sınıflandırmasında Yeni Bir Yaklaşım

Dursun Özgür Karakaş¹, İbrahim Yılmaz², Batuhan Hazer³, Özgür Dandin², İlker Sücüllü⁴

¹Okmeydanı Training and Research Hospital, Clinic of General Surgery, İstanbul, Turkey

²Gelibolu State Hospital, Clinic of General Surgery, Çanakkale, Turkey

Keywords: Pilonidal sinus, sacrococcygeal, classification

Anahtar Kelimeler: Pilonidal sinüs, sakrokoksigeal, sınıflandırma

Dear Editor;

Classification of pilonidal disease (PD) is necessary? This is an important question for adequate and standardized treatment of PD. There were a few classifications of PD in literature. Tezel¹ was classified PD into five types according to navicular area as Type I: asymptomatic pit, Type II: acute pilonidal abscess, Type III: pits in navicular area and previous abscess and drainage, Type IV: extensive disease and Type V: recurrent disease. Irkörücü et al.² were classified PD as Type I: pit(s) on the natal cleft, Type II: pit(s) on either side of the natal cleft, Type III: pits on both sides of the natal cleft, Type IV: complex PD with multiple pits on and beside the natal cleft and Type V: recurrent PD. Awad et al.³ was used scoring system for evaluation PD. Scoring system was based on sex, weight, hirsute and sinus characterization including number of sinus, site, size, recurrence and duration of disease.3

These classification models have missing points such as nonsacrococcygeal region or extention to lomber or perianal region. One third of our patients admitted and operated due to PD. We noticed that disease which extent to lomber region, turns to right or left side not extent midline. Disease which extent to perianal region, reach to 5 cm distance from anal verge and ends blindly in midline or fistula right or left side (outside of "Goodsall rule"). Recurrence occurs as a result of ingrown hairs stuck to open wounds generally. Asymptomatic patients are the patients who were examined for another disease and detected sinus orifice or sinus tissue at sacrococcygeal region. If a patient admit to surgery then he or she is not asymptomatic. Treatment of pilonidal abscess is drainage initially then adequate surgery performed.

We aimed to offer a new approach for classification of PD in the light of above issues. First five types covers sacrococcygeal region and the sixth type is about non-sacrococcygeal region. Classification of sacrococcygeal region based on dividing sacrococcygeal region into four parts by lines as intergluteal sulcus, gluteal region, lomber region and perianal region (Figure 1).

Classification of PD;

Type I: A: Limited at intergluteal sulcus with single sinus orifice B: Limited at intergluteal sulcus with more than one sinus orifice,

Type II: Orifices of sinus or fistula extent from intergluteal sulcus to right/left gluteal region,

Type III: A: Orifices of sinus or fistula extent from intergluteal sulcus to lomber region,

B: Orifices of sinus or fistula extent from intergluteal sulcus to perianal region,

Type IV: Complex pilonidal sinus (orifices of sinus or fistula extent from intergluteal sulcus to lomber and/or perianal and/or gluteal region),

Type V: Recurrent pilonidal sinus,



Address for Correspondence/Yazışma Adresi: Dursun Özgür Karakaş MD

Okmeydanı Training and Research Hospital, Clinic of General Surgery, İstanbul, Turkey
Phone: +90 212 238 79 00 E-mail: drdok1978@hotmail.com

Received/Geliş Tarihi: 05.12.2016 Accepted/Kabul Tarihi: 09.12.2016

This study was presented at the XV. Congress of Turkish Colon and Rectal Surgery on 19-23 May 2015 in Antalya.

³Bağcılar Tekden Hospital, Clinic of General Surgery, İstanbul, Turkey

⁴Haydarpaşa Sultan Abdülhamid Han Training and Research Hospital, Clinic of General Surgery, İstanbul, Turkey

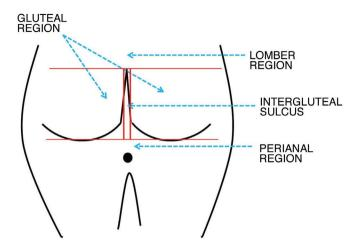

Figure 1. Lines and regions of classification

Type VI: Non-sacrococcygeal pilonidal sinus (umbilical, interdigital, genital (penis or vulva), breast, eyelid or mixed type such as umbilical and sacrococcygeal).

Classification of PD is important for adequate and standardized treatment. Intergluteal region is the starting point of sacrococcygeal PD and extents to gluteal, lomber or perianal region unclearly.

Ethics

Peer-review: Internally peer-reviewed.

Authorship Contributions

Surgical and Medical Practices: D.Ö.K., İ.Y., B.H., Ö.D., Concept: D.Ö.K., İ.S., Design: D.Ö.K., İ.Y., Data Collection or Processing: D.Ö.K., İ.Y., B.H., Ö.D., Analysis or Interpretation: D.Ö.K., İ.S., Literature Search: D.Ö.K., Ö.D., Writing: D.Ö.K., İ.S.

Conflict of Interest: No conflict of interest was declared by the authors.

Financial Disclosure: The authors declared that this study received no financial support.

References

- 1. Tezel E. A new classification according to navicular area concept for sacrococcygeal pilonidal disease. Colorectal Dis 2007;9:575-576.
- 2. Irkörücü O, Erdem H, Reyhan E. The best therapy for pilonidal disease: which management for which type? World J Surg 2012;36:691-692.
- Awad MM, Elbaset AA, Ebraheem S, Tantawy E, Elhafez MA, Elsayed AM.
 A scoring system as a method to evaluate pilonidal sinus disease to make an easy decision for its management. Indian J Plast Surg 2009;42:43-48.